Blowing a nose black and blue

Matteo Gelardi, Maria Luisa Fiorella, Eustachio Tarasco, Giovanni Passalacqua, Francesco Porcelli

Lancet 2009; 373: 780

Department of Ophthalmology and Otolaryngology (M Gelardi MD, M L Fiorella MD), and Department of Biology and Agro-Forestry and Environmental Chemistry (E Tarasco BS, F Porcelli BS), University of Bari, Italy; and Department of Internal Medicine, University of Genoa, Italy (G Passalacqua MD)

Correspondence to: Dr Giovanni Passalacqua, Allergy & Respiratory Diseases, Department of Internal Medicine, Padiglione Maragliano, L go R Benzi 10, 16132 Genoa, Italy passalacqua@unige.it In June, 2006, a 32 year-old woman, working as an architect at the archaeological site of Pompeii, noticed that her nose was blocked, especially the right nostril. When she blew her nose, the mucus was black. A few days later, she developed a dry cough, and intermittent fever. Her general practitioner referred her to an otolaryngologist. Nasal examination showed no abnormality, other than mild septal deviation. Skin-prick tests for allergy gave negative results, as did nasal smears for bacteria and fungi; CT of the sinuses showed nothing of note. Nonetheless, the patient's nasal blockage and rhinorrhoea worsened; she had occasional fever spikes, and was referred to an infectious-diseases specialist. Chest radiography and pulmonary function tests gave normal results; blood tests showed a high concentration of C-reactive protein, mild neutrophilia and, although no fungal hyphae had been found in nasal smears, antibodies to aspergillus. Oral itraconazole (100 mg daily) was therefore prescribed; 2 months later, no benefit had been observed.

We saw the patient in September, 2007. Nasal endoscopy, CT of the sinuses, and allergy tests again gave negative

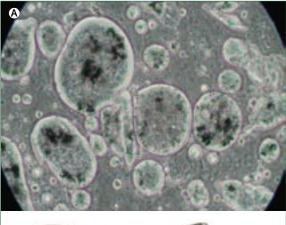

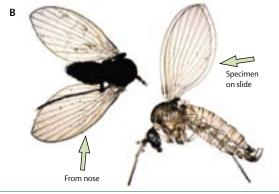

Figure: What is coming out of the nose?

(A) Nasal smear, showing small black objects; magnification ×1000.

(B) C albipunctata, a large two-winged object.

results. Nasal smears showed no fungi, but we observed black, amorphous bodies, which we interpreted as cellular debris (figure). We suggested that the patient clean her nose and sinuses with a douche, which allowed a continuous flow of saline through the nose. During the first washing, a small insect was expelled from the nostril; immediate symptomatic improvement ensued. The patient informed us, and the insect was collected, and identified as Clogmia albipunctata [=Telmatoscopus albipunctatus]. We deduced that the amorphous black objects were insect faeces. The fever, cough, and nasal obstruction completely resolved within a few dayshowever, the black discharge continued, although, given the mucociliary clearance rate, we had expected it to disappear in about 2 days. The patient became depressed and frustrated, and feared that she had other insects in her nose, although this possibility was excluded by CT and MRI. During a consultation, we noticed that she wore eyeliner. She confirmed that she sometimes used a kohl pencil. We asked her to stop. The black secretion disappeared within 2 days. We realised that kohl, mixed with tears, had been passing though an abnormally patent nasolacrimal duct, and produced the blackpigmented bodies previously identified as insect faeces. When the patient wore blue eyeliner, blue nasal secretions appeared.

Our lessons from this event? When usual diagnoses for common illnesses such as rhinitis1,2 are excluded, reflect on underlying mechanisms, and consider the (nearly) impossible. In this case, the nasolacrimal duct was, unusually, wide enough to host an insect, and to allow kohl fragments to enter the nose. What caused the systemic inflammation? The patient did not have conjunctivitis, although the conjunctiva was in direct contact with her eyeliner. Moreover, the inflammatory symptoms stopped after the fly was ejected. We therefore blame the fly.3 We note, however, that commercial kohl can contain more than 25 different substances, some of which can provoke allergy; health problems have been caused by kohl containing lead. We do not wish to issue a blanket warning against kohl. Ingredients of kohl vary markedly. In south Asia, and across much of the Muslim world, traditional recipes are regarded as medicinal. Much-feared Pashtun warriors historically applied kohl before surging into battle.

Acknowledgements

We thank $\bar{\text{Prof}}$ Giovanni Salamanna DIP TE RIS, University of Genova, for insect identification.

Contributors

All authors contributed to clinical management and discussion of the case, and to the preparation and revision of this report. All have seen and approved the final version.

References



- 1
- Bousquet J, Khaltaev N, Cruz AA, et al. Allergic rhinitis and its impact on asthma (ARIA) 2008 update. *Allergy* 2008; (suppl 63) 86: 8–160. Thomas M, Yawn BP, Price D, Lund V, Mullol J, Fokkens W. EPOS primary care guidelines: European position paper on the primary care diagnosis and management of rhinosinusitis and nasal polyps 2007—a summary. *Prim Care Respir J* 2008; 17: 79–89.
- Nwvill EM, Basson PA, Schoonraad JH, Swanepoel K. A case of nasal myiasis caused by the larvae of Telematoscopus albipunctatus (Williston) 1893 (Diptera: Psychodidae). S Afr Med J 1969; 43: 512–14.